

Wound Care Applications – Diabetic Foot

Diabetic foot -Plantar ulcer receiving standard wound care treatment and off loading duration 7 months and new post surgical wound.

START Plantar ulcer



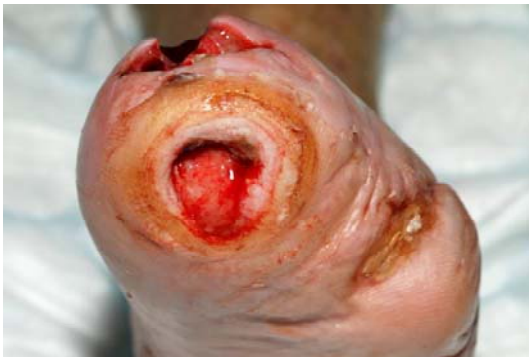

Week 2 of Vibro-Pulse®



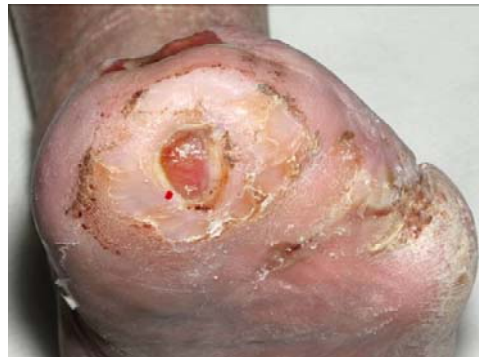

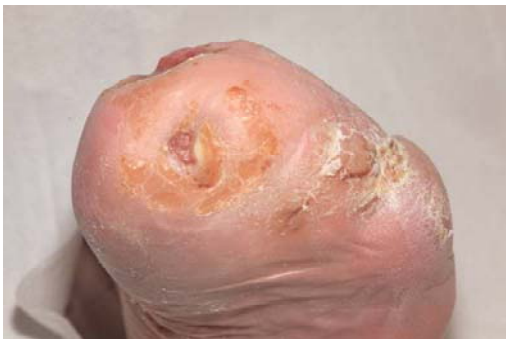

Week 4 of Vibro-Pulse®



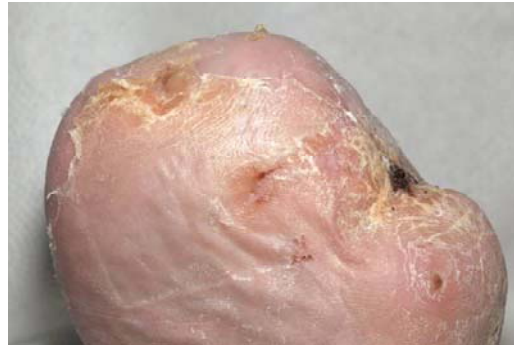

Week 6 of Vibro-Pulse®

54 year old type 2 diabetic. A history of distal vascular disease resulting in ulceration and peripheral ischemia. A number of amputation procedures to toes and metatarsal's

Peripheral arterial disease. Duplex scan showed mild to moderate left popliteal arterial multifocal disease, with single vessel run off below the knee not suitable for intervention.



Wound Care Applications – Diabetic Foot

Diabetic foot Plantar ulcer duration 7 months and new post surgical wound



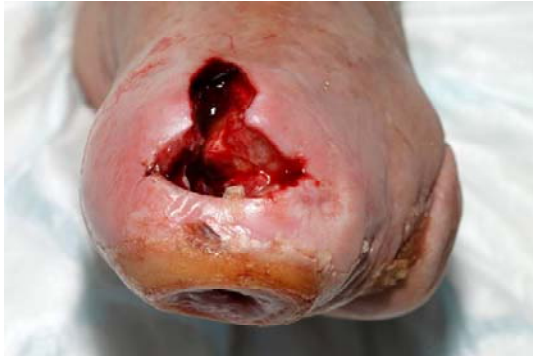

START



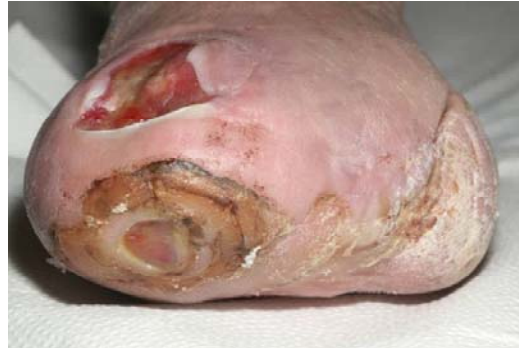

Week 2 of Vibro-Pulse®

Post surgical wound treated with standard treatments. Vibro-Pulse commenced 3 days post op.



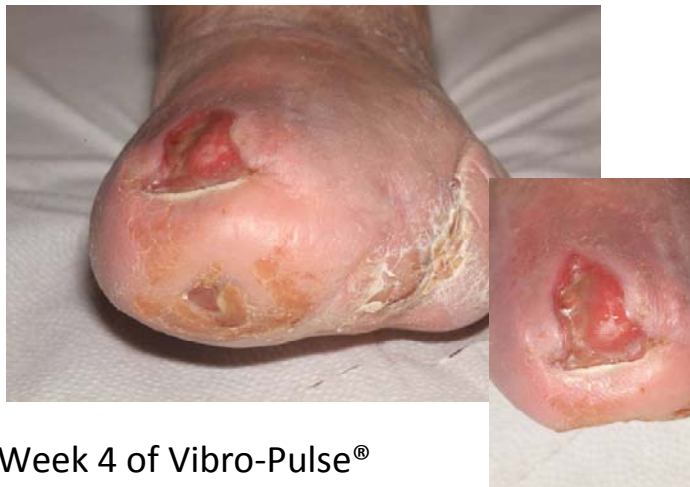

Week 4 of Vibro-Pulse®



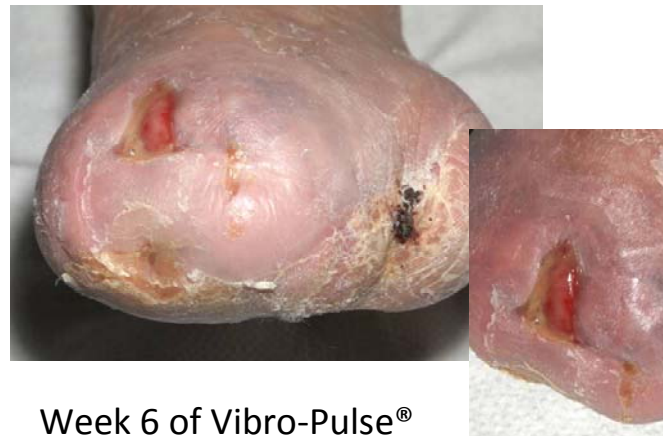

Week 6 of Vibro-Pulse®

